Zahn - Anatomie



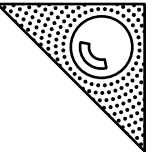

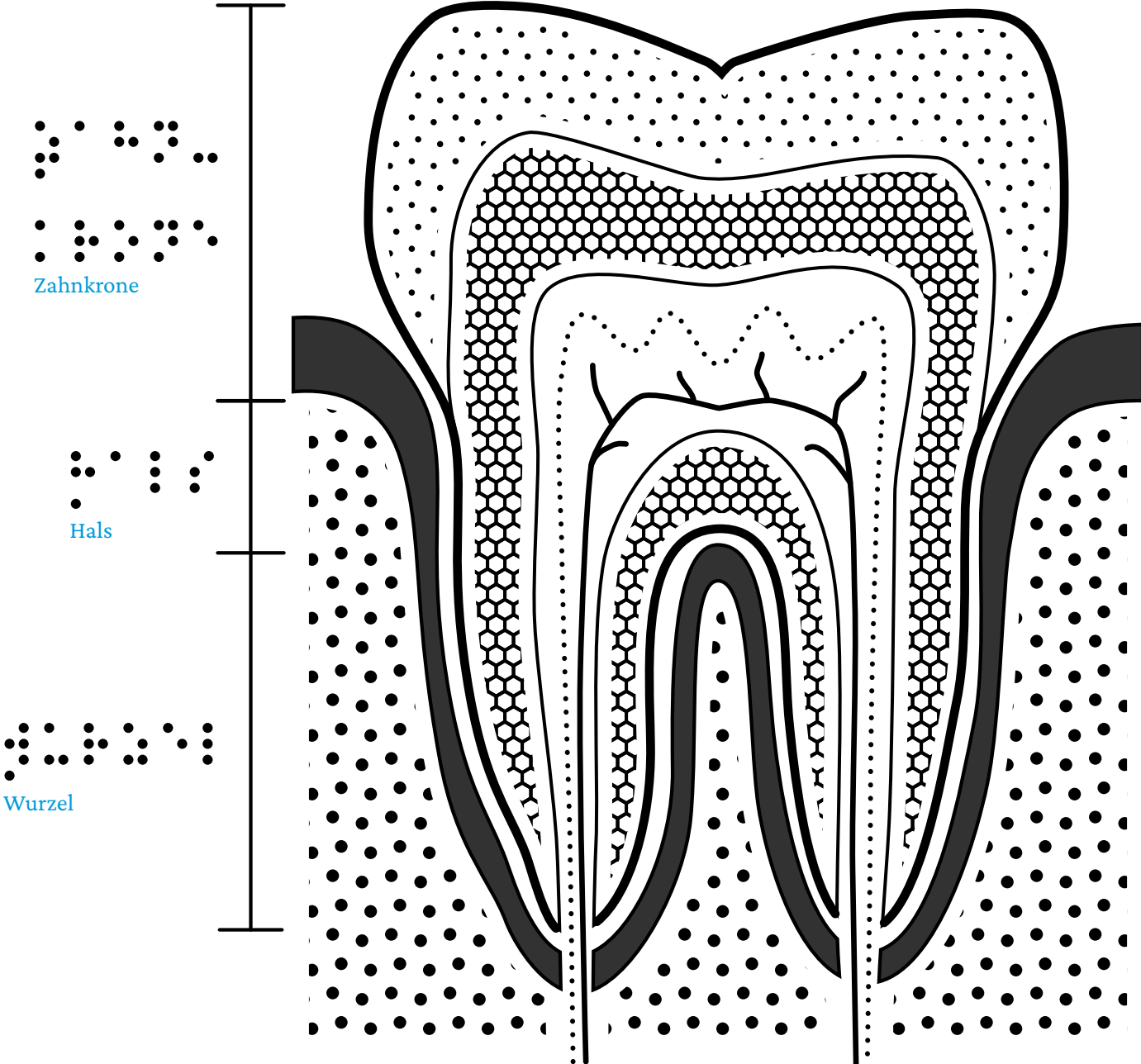

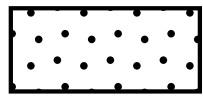

Zahnschmelz



Zahnbein



Zahnmark



Zahnfleisch



Knochen



Nerven



Blutgefäße

Zahnkrone

Hals

Wurzel